### CASE REPORT

**Open Access** 

# Tissue concentration of paraquat on day 32 after intoxication and failed bridge to transplantation by extracorporeal membrane oxygenation therapy

Anna Bertram<sup>1\*</sup>, Sascha Sebastian Haenel<sup>1</sup>, Johannes Hadem<sup>2</sup>, Marius M Hoeper<sup>3</sup>, Jens Gottlieb<sup>3</sup>, Gregor Warnecke<sup>4</sup>, Stanislav Kaschinski<sup>5</sup>, Carsten Hafer<sup>1</sup>, W Nikolaus Kühn-Velten<sup>6</sup>, Detlef Günther<sup>7</sup> and Jan T Kielstein<sup>1</sup>

#### Abstract

**Background:** Paraquat is a highly toxic herbicide, which not only leads to acute organ damage, but also to pulmonary fibrosis. There are only anecdotal reports of rescue lung transplantation, as paraquat is stored and only slowly released from different tissues. Bridging the time to complete depletion of paraquat from the body could render this exceptional therapy strategy possible, but not much is known on the time interval after which transplantation can safely be performed.

**Case presentation:** We report on a case of accidental paraquat poisoning in a 23 years old Caucasian man, who developed respiratory failure due to pulmonary fibrosis. The patient was listed for high urgency lung transplantion, and extracorporeal membrane oxygenation was implemented to bridge the time to transplantation. The patient died 32 days after paraquat ingestion, before a suitable donor organ was found. In postmortem tissue specimen, no paraquat was detectable anymore.

**Conclusion:** This case report indicates that complete elimination of paraquat after oral ingestion of a lethal dose is achievable. The determined time frame for this complete elimination might be relevant for patients, in which lung transplantation is considered.

Keywords: Paraquat, Poisoning, Extracorporeal membrane oxygenation, Lung transplantation

#### Background

Paraquat (1,1'-dimethyl-4,4' bipyridinium dichloride) is a highly toxic contact herbicide, which has been banned in Germany since 2007. However, there are still rare cases of paraquat intoxications with leftovers of paraquat purchased prior to the ban, mostly in form of suicide attempts. After oral ingestion, the intestinal absorption of paraquat is poor (1-5%), but still sufficient to elicit a severe and potentially fatal intoxication. Early toxicity includes oral, pharyngeal and gastrointestinal ulcerations and necroses, acute kidney injury and liver failure [1]. Ingestion of two or more mouthful of paraquat usually leads to circulatory failure within two days, whereas patients, who swallow not more than one mouthful, often survive the early phase of paraquat intoxication [2]. Late toxicity is mostly due to the storage of paraquat in alveolar macrophages, where it reacts with the highly abundant oxygen to form radicals and reactive oxygen species. The reactions of paraquat simultaneously deplete the body of antioxidants [3]. The consequences are pulmonary inflammation and fibrosis, which is the main cause of death in patients surviving the early phase of paraquat poisoning. In case of attempted suicide, the psychiatric background does not allow lung transplantation. In accidental paraquat ingestion, however, lung transplantation could be the only therapeutic strategy, if it



© 2013 Bertram et al.; licensee BioMed Central Ltd. This is an Open Access article distributed under the terms of the Creative Commons Attribution License (http://creativecommons.org/licenses/by/2.0), which permits unrestricted use, distribution, and reproduction in any medium, provided the original work is properly cited.

<sup>\*</sup> Correspondence: bertram.anna@mh-hannover.de

<sup>&</sup>lt;sup>1</sup>Department of Nephrology, Hannover Medical School, Carl Neuberg Street 1, Hannover 30625, Germany

Full list of author information is available at the end of the article

is performed after complete depletion of paraquat from the body to prevent recurrence of fibrosis in the allograft. The first attempt of lung transplantation in paraquat intoxication in 1968 failed as the single lung transplantation was performed as early as 7 days after intoxication of a 15 years old boy [4]. Due to recurrence of fibrosis in the allograft, these authors speculated already that paraquat stored in the tissue caused fibrosis of the allograft. Hence, complete depletion of paraguat from the body to prevent fibrosis of the allograft due to redistribution of paraquat from the tissue is necessary. After what time this complete depletion would occur is unknown. Yet the first successful lung transplantation reported by Walder et al. [5] was performed 44 days after intoxication. Here, we report on a case of accidental paraguat intoxication, in which we attempted to bridge the time to transplantation with extracorporeal membrane oxygenation.

#### **Case presentation**

A 23 years old Caucasian man was admitted to a local hospital after reporting that he had accidentally ingested paraquat. Allegedly he had filled the paraquat (Gramoxone<sup>®</sup>, 20% [weight/volume]) into a soda bottle a few days before in order to facilitate the dosing of the herbicide at his job as a gardener, avoiding the use of the industrial size original container. On a Monday morning he confused the bottle with the paraquat aliquot with a real soda bottle and accidentally swallowed one mouthful, which probably accounts for an ingested amount of paraquat of 6-10 g. He immediately provoked emesis and presented to the nearest emergency room. There, a gastric lavage was performed, 40 g of activated charcoal were administered and paraguat levels in serum (2.12 mg/l) and urine (350.00 mg/l) were determined (Figure 1A), suggesting that the ingested amount of

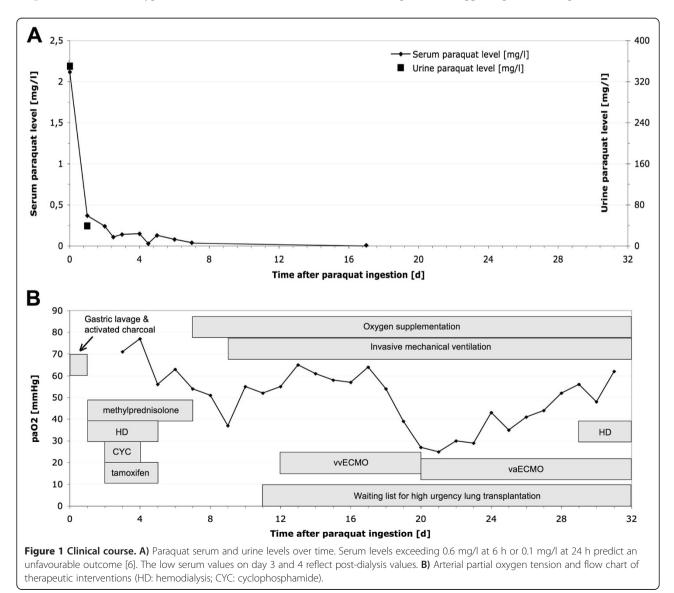

paraquat was at a lethal dose [6]. After developing acute non-oliguric kidney injury within 48 h, which is another known sign indicating a fatal outcome [7], the patient was transferred to our tertiary care centre for further treatment. At this time, the patient did not report any shortness of breath, nausea, pain or impaired diuresis. Physical examination revealed mild jaundice and swelling and redness of the throat. Laryngoscopy showed redness and necroses of the hypopharynx, the epiglottis and the vocal cords. Otherwise, physical examination was unremarkable, with normal findings for chest and abdominal examination and a normal chest X-ray (Figure 2A). Forced vital capacity was reduced to 38% predicted on day 4, the alveolararterial oxygen gradient was 34 mmHg. Laboratory values revealed pathological liver function tests, mildly elevated inflammatory parameters and acute kidney injury (Table 1), so daily hemodialysis was started. Using the GENIUS® system with a sleddFlux dialysator (Fresenius Medical Care GmbH, Bad Homburg, Germany) and a blood flow of 300 ml/min, a paraguat clearance of 122 ml/min was achieved. No paraquat (i.e., < 0.01 mg/l) was detectable in the collected spent dialysate. In addition, a therapy with methylprednisolone  $(5 \times 1 \text{ g i.v.})$  and cyclophosphamide (15 mg/kg bodyweight per day i.v. for two days) was started to delay the development of pulmonary fibrosis [8]. Additionally, we initiated treatment with tamoxifen  $(3 \times 20 \text{ mg p.o.})$ , for which a hormone-independent antiproliferative and anti-inflammatory effect is well known in retroperitoneal fibrosis [9]. However, 72 h after paraquat ingestion, desaturation occured, and the patient had to be transferred to the medical intensive care unit. Due to progressive respiratory failure, oxygen supplementation had to be started despite its potentially enhancing effect on paraquat toxicity [3]. On the 9th day after paraquat ingestion, invasive ventilation became necessary due to the progression of pulmonary fibrosis (Figure 2B). Because of the convincing negation of a suicidal attempt, confirmed by repeated psychiatric evaluation, we decided to list the patient for high urgency double lung transplantation. The patient's condition worsened progressively with development of a systemic inflammatory response syndrome. On his 12th hospital day, FiO2 had to be increased from 50 to 100% due to deteriorated oxygenation, and a veno-venous extracorporeal membrane oxygenation (vvECMO) was implemented (Figure 2C-D). Even with maximum support by vvECMO, multiple drastic declines in gas exchange led to hemodynamic instability, so that the veno-venous system had to be switched to veno-arterial ECMO (vaECMO) on the 20th day. After initial stabilization on a poor clinical level, septic multiorgan dysfunction with kidney, liver and hemodynamic failure developed from the 29th day on. Thirty-two days after paraquat ingestion, the patient died from cardiac failure with pulseless electrical activity. An autopsy was performed, showing fibrotic remodelling of the lungs and ubiquitous signs of shock, such as swelling of the brain, liver and kidneys. Postmortem tissue specimens were examined for paraguat levels (Table 2). For this

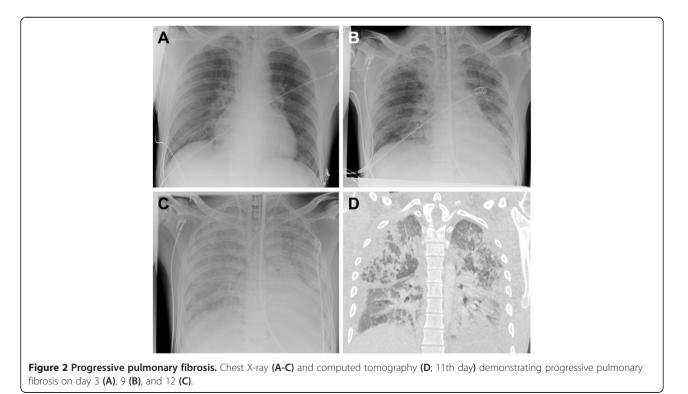

paraquat ingestion); pathological values are bold			
Parameter	Measured value	Standard value	
Leukocytes	17.7 / nl	4.4 – 11.3 / nl	
Erythrocytes	4.65 / fl	4.50 – 5.90 / fl	
Hemoglobin	14.5 g/dl	13.5 – 17.5 g/dl	
MCV	84.5 fl	80 – 100 fl	
MCH	31.2 pg	26 – 34 pg	
MCHC	36.9 g/dl	31 – 37 g/dl	
INR	1.17	0.9 – 1.25	
aPTT	26 sec	26 – 35 sec	
s-potassium	3.8 mmol/l	3.6 – 5.4 mmol/l	
s-sodium	130 mmol/l	138 – 148 mmol/l	
s-chloride	90 mmol/l	97 – 108 mmol/l	
s-calcium	2.41 mmol/l	2.15 – 2.60 mmol/l	
s-phosphate	1.60 mmol/l	0.83 – 1.67 mmol/l	
s-CRP	10 mg/l	< 8 mg/l	
s-creatinine	387 µmol/l	59 – 104 µmol/l	
s-urea	18.2 mmol/l	3.3 – 6.7 mmol/l	
s-CK	138 U/I	< 171 U/I	
s-AST	697 U/I	< 35 U/I	
s-ALT	1030 U/I	< 45 U/I	
s-GLDH	601 U/I	< 7 U/I	
s-AP	138 U/I	40 – 129 U/I	
s-γGT	441 U/I	< 55 U/I	
s-CHE	6.08 U/I	5.32 – 12.91 U/I	
s-LDH	393 U/I	< 248 U/I	
s-bilirubin	75 μmol/l	< 17 µmol/l	

Table 1 Laboratory values after referral (3rd day afterparaquat ingestion); pathological values are bold

purpose, frozen tissue specimens were mechanically homogenized, extracted with perchloric acid and neutralized. After pre-purification, paraquat levels in extracts or serum samples were quantified by reverse-phase HPLC and UV detection at 270 nm with a detection limit of 0.01 mg/l for serum and 0.2  $\mu$ g/g for processed tissues (intraassay imprecision 2.4%).

Treatment options in paraquat poisoning are limited. This holds especially true for the use of extracorporeal treatment methods, which are currently evaluated in a standardized approach [10]. Since the main problems arise from irreversible lung damage, the major goal is to reduce intestinal absorption and enhance elimination of paraquat before it can be stored in the tissue. Administration of activated charcoal and gastric lavages are regularly performed. However, intestinal absorption of paraquat is a rapid process and high paraquat plasma levels are reached within minutes to 4 hours after paraquat ingestion [11]. When our patient came to the hospital approximately 6 h after paraquat ingestion, serum levels might already have

Page 4 of 6

Table 2 Paraquat levels in	different tissues /	materials
----------------------------	---------------------	-----------

Tissue / material	Paraquat level	
Bronchoalveolar lavage	< 0.01 mg/l*	
Muscle biopsy	< 0.2 µg/g*	
Fat biopsy	< 0.2 µg/g*	
Autopsy tissue specimens		
Brain	< 0.2 μg/g	
Bone marrow	< 0.2 μg/g	
Heart	< 0.2 μg/g	
Kidney	< 0.2 μg/g	
Liver	< 0.2 μg/g	
Lung	< 0.2 μg/g	
Spleen	< 0.2 μg/g	
Thyroid gland	< 0.2 μg/g	
Pancreas	< 0.2 μg/g	
Bowel	< 0.2 μg/g	
Bile	< 0.2 μg/g	

17 d after paraquat ingestion.

reached their maximum, so charcoal administration and gastric lavage probably had no effect.

Although paraquat is eliminated by the kidneys, forced diuresis has no proven benefit on mortality. The early initiation of charcoal hemoperfusion within the first hours after paraquat poisoning seems to have a beneficial prognostic effect on survival [12], but the majority of patients with paraquat poisoning do not benefit from extracorporeal methods including hemoperfusion, hemodialysis or hemofiltration [13,14]. The reason for that might be that the ingested paraquat reaches the lungs before renal replacement therapy can be implemented. Paraquat is stored in different tissues, expecially the lung, but also in brain, liver, kidney, bile and muscle in varying amounts [15-17], from where it is only released slowly. Finally, immunosuppressive therapy regimens and antioxidants [18] have been used to prevent the development of fibrosis, including high-dose steroids, cyclophosphamid [8], and sirolimus [19], with varying success. But even with this aggressive therapy, pulmonary fibrosis develops in most patients including ours, so that lung transplantation seems to be the last option in absence of contraindications. However, lung transplantation can only be successful, if the body is completely depleted of paraquat. Otherwise, fibrosis would potentially recur in the allograft. The first attempt of single lung transplantation in a case of paraquat poisoning was reported as early as 1968. The transplantation was performed seven days after accidental paraquat ingestion, when there was still paraquat detectable in the patient's blood (0.4 mg/l) and the explanted left lung (8.50  $\mu$ g/g). Two weeks after the transplantation, the patient died from respiratory failure. Postmortem histopathology revealed

the same paraquat-induced fibrotic changes in both the native right and the transplanted left lung, indicating a recurrence of fibrosis caused by paraquat released from its body stores. At this time, no paraquat could be detected in both the native and the transplanted lung postmortem, but other tissues were not examined [4]. Walder et al. [5] reported the first successful single lung transplantations performed 44 days after paraquat ingestion. The patients showed no signs of recurrent pulmonary fibrosis in the allograft and survived at least one year. However, serum was free from detectable paraquat levels as early as 4 d after paraquat ingestion, when serum levels still reached 0.15 mg/l in our patient despite daily hemodialysis.

Our patient was listed for high-urgency lung transplantation, because all of the described treatment strategies failed. We used extracorporeal support to bridge the time to transplantation, but the patient developed septic multiorgan failure and finally died before a suitable donor organ was available. In postmortem tissue specimen no paraquat could be detected, suggesting that lung transplantation would potentially have been successful. Furthermore, the donation of otherwise undamaged organs would have been possible without endangering the recipient, as has been demonstrated for corneas in single cases [20].

#### Conclusions

In a variety of tissue samples obtained postmortem, we can show that complete elimination paraquat after oral ingestion of a lethal dose is achievable. The determined time frame for this complete elimination might be relevant for patients, in which lung transplantation is considered.

#### Consent

Written informed consent was obtained from the patient's legal representative for publication of this Case report and any accompanying images. A copy of the written consent is available for review by the Series Editor of this journal.

#### Abbreviations

vvECMO: Veno-venous extracorporeal membrane oxygenation; vaECMO: Veno-arterial extracorporeal membrane oxygenation.

#### **Competing interests**

The authors declare that they have no competing interests.

#### Authors' contributions

JH, MH, JG, GW, CH and JTK were the treating physicians of the patient reported. DG performed autopsy. NKV conducted the measurement of paraquat. AB, SSH, SK and JTK evaluated the test results and designed the manuscript and figures. All of the authors have participated in the discussion and in writing of the submitted manuscript. All authors read and approved the final manuscript.

#### Acknowledgement

The publication of the study is supported by the DFG-project "Open Access Publication".

#### Author details

<sup>1</sup>Department of Nephrology, Hannover Medical School, Carl Neuberg Street 1, Hannover 30625, Germany. <sup>2</sup>Department of Gastroenterology, Hepatology and Endocrinology, Hannover Medical School, Carl Neuberg Street 1, Hannover 30625, Germany. <sup>3</sup>Department of Pneumology, Hannover Medical School, Carl Neuberg Street 1, Hannover 30625, Germany. <sup>4</sup>Department of Cardiothoracic, Transplantation and Vascular Surgery, Hannover Medical School, Carl Neuberg Street 1, Hannover 30625, Germany. <sup>5</sup>Institute for Radiology, Hannover Medical School, Carl Neuberg Street 1, Hannover 30625, Germany. <sup>6</sup>Medical Laboratory of Bremen, Haferwende 12, Bremen 28357, Germany. <sup>7</sup>Hannover Medical School, Institute for Forensic Medicine, Carl Neuberg Street 1, Hannover 30625, Germany.

#### Received: 10 April 2013 Accepted: 15 August 2013 Published: 6 September 2013

#### References

- Grant H, Lantos PL, Parkinson C: Cerebral damage in paraquat poisoning. Histopathology 1980, 4:185–195.
- Bismuth C, Garnier R, Dally S, Fournier PE, Scherrmann JM: Prognosis and treatment of paraquat poisoning: a review of 28 cases. J Toxicol Clin Toxicol 1982, 19:461–474.
- Delaunois LM: Mechanisms in pulmonary toxicology. Clin Chest Med 2004, 25:1–14.
- Matthew H, Logan A, Woodruff MF, Heard B: Paraquat poisoning–lung transplantation. Br Med J 1968, 3:759–763.
- Walder B, Brundler MA, Spiliopoulos A, Romand JA: Successful single-lung transplantation after paraquat intoxication. *Transplantation* 1997, 64:789–791.
- Proudfoot AT, Stewart MS, Levitt T, Widdop B: Paraquat poisoning: significance of plasma-paraquat concentrations. *Lancet* 1979, 2:330–332.
- Kim SJ, Gil HW, Yang JO, Lee EY, Hong SY: The clinical features of acute kidney injury in patients with acute paraquat intoxication. *Nephrol Dial Transplant* 2009, 24:1226–1232.
- Lin JL, Lin-Tan DT, Chen KH, Huang WH: Repeated pulse of methylprednisolone and Cyclophosphamide with continuous Dexamethasone therapy for patients with severe paraquat poisoning. *Crit Care Med* 2006, 34:368–373.
- Van Bommel EF, Pelkmans LG, Van Damme H, Hendriksz TR: Long-term safety and efficacy of a tamoxifen-based treatment strategy for idiopathic retroperitoneal fibrosis. *Eur J Intern Med* 2013, 24:444–450.
- Lavergne V, Nolin TD, Hoffman RS, Roberts D, Gosselin S, Goldfarb DS, Kielstein JT, Mactier R, Maclaren R, Mowry JB, Bunchman TE, Juurlink D, Megarbane B, Anseeuw K, Winchester JF, Dargan PI, Liu KD, Hoegberg LC, Li Y, Calello DP, Burdmann EA, Yates C, Laliberté M, Decker BS, Mello-Da-Silva CA, Lavonas E, Ghannoum M: The EXTRIP (EXtracorporeal TReatments in poisoning) workgroup: guideline methodology. *Clin Toxicol (Phila)* 2012, 50:403–413.
- Bennett PN, Davies DS, Hawkesworth GM: In vivo absorption studies with paraquat and diquat in the dog [proceedings]. Br J Pharmacol 1976, 58:284P.
- Hsu CW, Lin JL, Lin-Tan DT, Chen KH, Yen TH, Wu MS, Lin SC: Early hemoperfusion may improve survival of severely paraquat-poisoned patients. *PLoS One* 2012, 7:e48397.
- Hampson EC, Pond SM: Failure of haemoperfusion and haemodialysis to prevent death in paraquat poisoning. A retrospective review of 42 patients. *Med Toxicol Adverse Drug Exp* 1988, 3:64–71.
- Koo JR, Kim JC, Yoon JW, Kim GH, Jeon RW, Kim HJ, Chae DW, Noh JW: Failure of continuous venovenous hemofiltration to prevent death in paraquat poisoning. *Am J Kidney Dis* 2002, **39**:55–59.
- 15. Russell LA, Stone BE, Rooney PA: **Paraquat poisoning: toxicologic and pathologic findings in three fatal cases.** *Clin Toxicol* 1981, **18**:915–928.
- Licker M, Schweizer A, Hohn L, Morel DR, Spiliopoulos A: Single lung transplantation for adult respiratory distress syndrome after paraquat poisoning. *Thorax* 1998, 53:620–621.
- Dinis-Oliveira RJ, De Pinho PG, Santos L, Teixeira H, Magalhães T, Santos A, De Lourdes Bastos M, Remião F, Duarte JA, Carvalho F: Postmortem analyses unveil the poor efficacy of decontamination, anti-inflammatory and immunosuppressive therapies in paraquat human intoxications. *PLoS One* 2009, 4:e7149.

- Gawarammana IB, Buckley NA: Medical management of paraquat ingestion. Br J Clin Pharmacol 2011, 72:745–757.
- Lorenzen JM, Schonenberger E, Hafer C, Hoeper M, Kielstein JT: Failed rescue therapy with rapamycin after paraquat intoxication. *Clin Toxicol* (*Phila*) 2010, 48:84–86.
- 20. Tsai TY, Weng CH, Lin JL, Yen TH: Suicide victim of paraquat poisoning make suitable corneal donor. *Hum Exp Toxicol* 2011, **30**:71–73.

#### doi:10.1186/2050-6511-14-45

**Cite this article as:** Bertram *et al.*: **Tissue concentration of paraquat on** day 32 after intoxication and failed bridge to transplantation by extracorporeal membrane oxygenation therapy. *BMC Pharmacology and Toxicology* 2013 14:45.

## Submit your next manuscript to BioMed Central and take full advantage of:

- Convenient online submission
- Thorough peer review
- No space constraints or color figure charges
- Immediate publication on acceptance
- Inclusion in PubMed, CAS, Scopus and Google Scholar

BioMed Central

(

• Research which is freely available for redistribution

Submit your manuscript at www.biomedcentral.com/submit